



Case Report

Exclusive palmoplantar maculopatchy lesions in a patient of secondary syphilis

Aishni Shah¹, Trisha Patel¹, Jalpa Patel¹, Rita Vora^{1,*}

¹Dept. of Skin & VD, Shree Krishna Hospital, Anand, Gujarat, India



ARTICLE INFO

Article history:

Received 14-11-2020

Accepted 20-11-2020

Available online 05-12-2020

Keywords:

Hyperpigmentation

Secondary Syphilis

Treponema Pallidum

ABSTRACT

Syphilis, sexually transmitted disease which is caused by spirochete bacterium, *Treponema pallidum*. It presents with a spectrum of lesions and the signs and symptoms of syphilis vary depending on which of the four stages it presents. One needs a high level of clinical suspicion and keen history taking are required to identify the underlying syphilis, which is very commonly masked as some other cutaneous condition. Many different skin diseases may have lesions with an annular maculo-papular erythematous morphology and scaling, e.g., pityriasis rosea of Gibert, actinic porokeratosis, erythema annulare centrifugum, granuloma annulare, subacute or discoid lupus erythematosus and certain annular variants of psoriasis.¹ Some of these also have palmo-plantar involvement where these need to be differentiated from the rash of secondary syphilis. The present article addresses a case of solely palmoplantar hyperpigmented lesion without any clinical evidence of secondary syphilis.

© This is an open access article distributed under the terms of the Creative Commons Attribution License (<https://creativecommons.org/licenses/by/4.0/>) which permits unrestricted use, distribution, and reproduction in any medium, provided the original author and source are credited.

1. Introduction

Syphilis is a common sexually, blood contracted or congenitally transmitted disease. It can be divided into primary syphilis, secondary syphilis, tertiary syphilis, and neurosyphilis. Its florid presentation renders the name “the great imitator” to it.² Syphilis is a chronic disease which clinically present with a waxing and waning course. The cutaneous manifestations of secondary syphilis include mainly macular, papular or pustular and also lichenoid, papulopustular, psoriasiform, vesicular or corymbiform lesions.^{2,3} Although the clinical features allow the diagnosis of secondary syphilis in most cases, it may be at times difficult to differentiate it from other annular maculo-papular dermatoses with scaling. Histology of secondary syphilitic lesions may show considerable variations, depending on the clinical morphology of eruption. Dermoscopy has been most often used to improve the diagnostic accuracy in the clinical evaluation of pigmented skin lesions but it has also been found useful

in the assessment of vascular structures that are not visible to the naked eye. Serologic testing remains gold standard for diagnosis of syphilis and penicillin G is treatment of choice. Here by we report a case of secondary syphilis with hyperpigmented macules over palm and soles with hyperpigmented papules over labia majora

2. Case Report

A 23 years old married, nulliparous female presented to dermatology out-patient department with complaint of hyperpigmented lesions over both palms and soles. Cutaneous examination showed multiple ill-defined bilaterally symmetrical, hyperpigmented, discrete round macules of size 5-10 mm over palm and medial border of foot since 2 months. Bilateral inguinal lymph nodes were enlarged, tender, palpable, spherical in shape and with size of 1 cm diameter, soft in consistency, mobile and skin was normal. Bilateral epitrochlear lymph node were palpable. Oro genital examination was normal. Buschke–Ollendorf sign was negative. She had no history of any genital lesions in past. She is married since 7 years and she has history

* Corresponding author.

E-mail address: ritavv@charutarhealth.org (R. Vora).

of unprotected penovaginal intercourse with 3 unknown partners before marriage and with multiple partners over a period of last 2 years. There was no significant family history. A 4 mm skin punch biopsy was taken which showed squamous epithelium with mounds of orthokeratosis and mild hypergranulosis. The underlying papillary dermis shows sparse to mild perivascular lymphoplasmacytic inflammatory infiltrate and was conclusive of secondary syphilis. Rapid plasma regain test was positive with 1:32 titer. Patient's *Treponema pallidum* hemagglutination assay was positive. Patient's husband had no complaints and his RPR & TPHA test was negative. With a diagnosis of palmoplantar syphilis, benzathine penicillin 2.4 MU intramuscular injection was given.



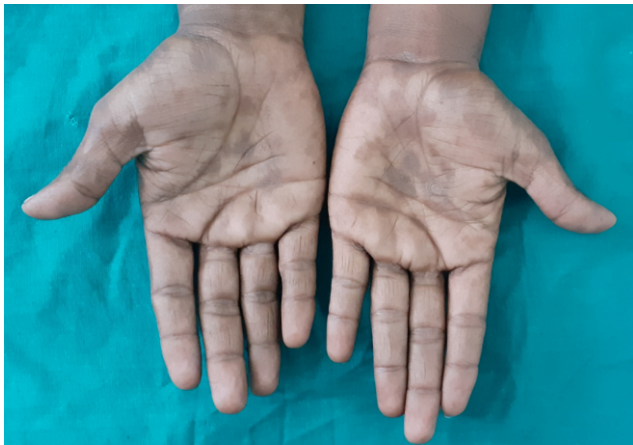

Fig. 1: Multiple ill-defined bilaterally symmetrical, hyperpigmented, discrete round macules of size 5-10 mm over both palm



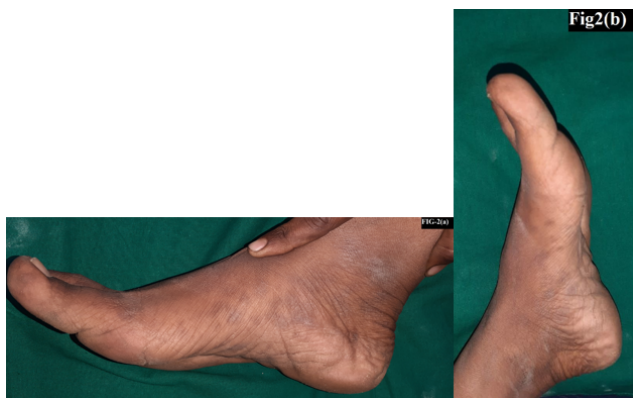

Fig. 2: 2(a): Multiple ill-defined bilaterally symmetrical, hyperpigmented, discrete round macules of size 5-10 mm over medial border of right foot, 2(b): multiple ill-defined bilaterally symmetrical, hyperpigmented, discrete round macules of size 5-10 mm over medial border left foot

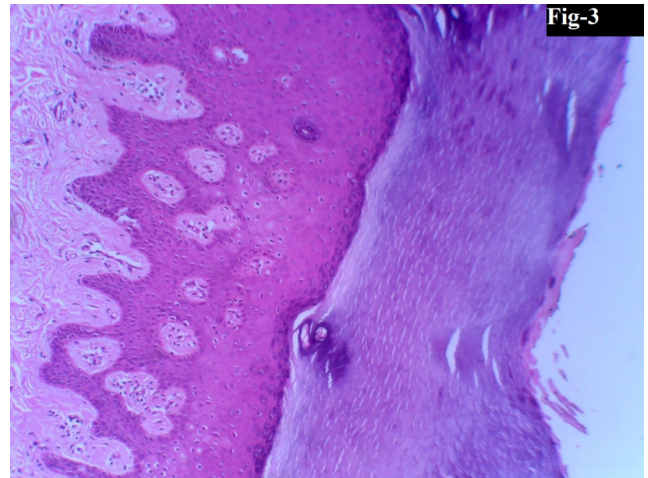

Fig. 3: Squamous epithelium with mounds of orthokeratosis and mild hypergranulosis and The underlying papillary dermis shows sparse to mild perivascular lymphoplasmacytic inflammatory infiltrate

3. Discussion

Syphilis is a sexually transmitted disease which is caused by *Treponema pallidum*. The primary lesions mostly occur over the genitals, anus, oral cavity, lips, pharyngeal, and nipple-areola.⁴ *Treponema pallidum* is a motile, gram positive bacterium transmitted via sexual, oral-genital or oral-anal contact, contact with contaminated material, and intra-uterine transmission.⁵

Clinically, syphilis is classified into four stages: Primary, secondary, latent (early and late) and tertiary. The first stage is manifested by painless ulcers which are called hard chancre that disappear within 6 weeks. Syphilis chancre is painless and may be localized in areas out of sights such as rectum and vagina. If it remains untreated, secondary stage appears within 10 weeks which includes low grade fever, malaise, headache, lymphadenopathy and cutaneous eruption which can be macular, papular, pustular etc. Macular syphilide presents as pinkish or coppery red or greyish macules which are discrete, usually less than 1 cm in size, round or oval in shape and non-scaly. Papular syphilide presents as dull red or skin colored or greyish, discrete, annular, circinate or corymbose pattern. Secondary syphilis also characterized by moth eaten alopecia, lichen syphiliticus, mucous patches and snail track ulcers in buccal mucosa also occur. If not recognized and treated properly, syphilis may progress into the devastating tertiary stage, which results in spread of spirochete to nervous system, heart and bone.⁶ In secondary syphilis Iritis, anterior uveitis, arthritis, and glomerulonephritis or nephrotic syndrome also seen. Circulating immune complexes that contain treponemal antigen and human fibronectin, together with antibody and complement, are present in this stage of infection, and their deposition in relevant organs is thought

to play a role in the pathogenesis of these syndromes.⁷ Usually all patients who have secondary syphilis have antibody to cardiolipin, detectable in tests such as the Rapid Plasma Reagin (RPR) or VDRL tests.⁸ Antibody to treponemal outer membrane proteins, as measured in tests such as the MHA-TP (microhemagglutinating antibody to *Treponema pallidum*) test, is also uniformly positive. Secondary syphilis shows variability in histopathological examination and can be easily misinterpreted so one needs high level of knowledge to diagnose secondary syphilis. Treatment of secondary syphilis with 2.4×10^6 units of benzathine penicillin seems gold standard to majority of patients, even though some authorities have recorded a serologic failure rate as high as 25%.

4. Conclusion

We have reported a case of secondary syphilis with exclusive palmoplantar hyperpigmented maculopatchy lesions in a patient without any other clinical features of secondary syphilis and history of sexual exposure with multiple partners in last 2 years. The systemic and atypical cutaneous manifestations that syphilis may present with, epitomize the need for maintaining a high level of clinical suspicion.

5. Source of Funding

No financial support was received for the work within this manuscript.

6. Conflict of Interest

The authors declare they have no conflict of interest.

References

1. Tognetti L, Sbrano P, Fimiani M, Rubegni P. Dermoscopy of Bielt's sign and differential diagnosis with annular maculo-papular rashes with scaling. *Indian J Dermatol, Venereol, Leprol.* 2017;83(2):270–3. doi:10.4103/0378-6323.196318.
2. Jeerapaet P, Ackerman AB. Histologic patterns of secondary syphilis. *Arch Dermatol.* 1973;107(3):373–7.
3. Baughn RE, Musher DM. Secondary Syphilitic Lesions. *Clin Microbiol Rev.* 2005;18(1):205–16. doi:10.1128/cmr.18.1.205-216.2005.
4. Wang XY, Juliandri, Liu ZJ, Zhang JW, Liu YY, Da-Guang W, et al. A Case of Secondary Syphilis with the Extragenital Chancre on the Nipple. *Case Rep Dermatol Med.* 2020;2020:1–3. doi:10.1155/2020/2391907.
5. Brightman VJ. Sexually transmitted and blood borne infections. Ontario: BC Decker Inc; 2000. p. 638–51.
6. Mattei PL, Beachkofsky TM, Gilson RT, Wisco OJ. Syphilis: a reemerging infection. *Am Fam Physician.* 2012;86(5):433–40.
7. Jorizzo JL, McNeely MC, Baughn RE, Solomon AR, Cavallo T, Smith EB. Role of Circulating Immune Complexes in Human Secondary Syphilis. *J Infect Dis.* 1986;153(6):1014–22. doi:10.1093/infdis/153.6.1014.
8. Baughn RE, Schell RF. Immune responses to *Treponema pallidum* and *Borrelia burgdorferi*. In: Rich RR, editor. Principles and practice of clinical immunology. vol. 7. Mosby, St. Louis, Mo; 2001. p. 1–27.

Author biography

Aishni Shah, IIIrd Year Resident

Trisha Patel, IInd Year Resident

Jalpa Patel, Ist Year Resident

Rita Vora, Senior Professor

Cite this article: Shah A, Patel T, Patel J, Vora R. Exclusive palmoplantar maculopatchy lesions in a patient of secondary syphilis. *IP Indian J Clin Exp Dermatol* 2020;6(4):400-402.