



Case Report

Acute necrotizing acral erythema associated with hepatitis C: Histopathological dermoscopic correlation

Niraj Dhinoja¹, Devna Pillai¹, Kishan Jadav¹, Rita Vora^{1*}

¹Dept. of Dermatology, Pramukh Swami Medical College, Bhaikaka University, Anand, Gujarat, India



ARTICLE INFO

Article history:

Received 04-04-2024

Accepted 12-07-2024

Available online 04-09-2024

Keywords:

Acute necrolytic acral erythema

Hepatitis C

Dermoscopy

Histopathology

ABSTRACT

Necrotizing acral erythema (NAE) is a rare disease associated with hepatitis C and is considered as diagnostic marker. Clinical findings are well-circumscribed hyperpigmented papules and thick adherent scaly plaques symmetrically distributed on the dorsum of the foot. From a clinical perspective, NAE shares similarities with other conditions such as necrotizing erythema migrans (NME), enteropathic acrodermatitis (AE), and pellagra. To clearly distinguish NAE from similar conditions, a better understanding of its causes and histopathological features is important. NAE often follows a pattern of worsening and improving symptoms. Dermoscopy is noninvasive and can be an important tool in differentiating NAE from other necrotizing erythema and aids in diagnosis. Oral zinc therapy is the most effective treatment method regardless of HCV infection. Here, we present rare case report of a 46-year-old male patient who presented with clear fluid bullae and surrounding erythema in the lower extremity due to HCV infection with improvement after oral zinc treatment.

This is an Open Access (OA) journal, and articles are distributed under the terms of the [Creative Commons Attribution-NonCommercial-ShareAlike 4.0 License](https://creativecommons.org/licenses/by-nc-sa/4.0/), which allows others to remix, tweak, and build upon the work non-commercially, as long as appropriate credit is given and the new creations are licensed under the identical terms.

For reprints contact: reprint@ipinnovative.com

1. Introduction

Necrotizing acral erythema (NAE) is a rare disease associated with hepatitis C.¹ It has two stages: the acute stage is characterized by erosions, bullae, and erythematous or purple papules. In chronic stage, well defined plaques with erythema, lichenification, secondary pigmentation and thin surface scales form in the marginal layer. Treatment with oral zinc therapy has achieved incredible results.

2. Case Report

A 46-year-old chronic alcoholic male patient came to our dermatology department with complaints of edema, numerous blisters with few raw areas on the both leg including feet, for 15 days. Additionally, he had been complaining of yellowing in his eyes and abdominal pain

for 15 days. There is no history of similar complaints like before. Skin examination revealed an erythematous ring with abundant clear fluid filled bullae approximately 2x2 to 3x4 cm² and abundant clear fluid on the lower extremities (Figure 1 a-b). There is also pitting edema in the legs and feet. Yellowing of the sclera is appreciated. Routine blood investigation revealed increased total count, neutrophils, low haemoglobin, elevated serum alkaline phosphatase (ALP), total, direct and indirect bilirubin, C- reactive protein, erythrocyte sedimentation rate (ESR), decreased total protein and albumin. Raised prothrombin and activated partial thromboplastin time. Serological test shows Hepatitis C virus - Positive and HIV – Non reactive. Urine routine microscopy revealed bilirubin 3+++ and protein trace. Histopathological examination revealed acantholytic epidermis with subcorneal blistering, hypergranulosis, acanthosis and neutrophilic exocytosis. Dermoeidermal junction shows small foci of haemorrhage. Dermis

* Corresponding author.

E-mail address: ritavv@charutarhealth.org (R. Vora).

shows perivascular and periadnexal mixed inflammatory infiltrate (Figure 2b). Dermoscopy revealed white globules, brown globules, reddish brown, red dots, and yellow globules associated with acanthosis, epidermal melanin, red cell extravasation, telangiectasia, and serous dryness, respectively (Figure 2a). Based on clinical, laboratory, dermoscopic and histopathological examination, we reached a diagnosis of necrotizing acral erythema. The patient was treated with 167.86 mg of zinc orally twice a day and topical 2% fusidic acid cream for 2 weeks, and a significant improvement in the lesions was observed (Figure 1c-d).



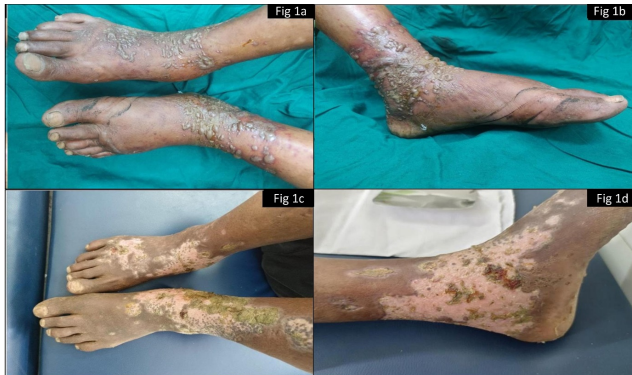

Figure 1: a and b: Pre-treatment; c: and d: Post-treatment

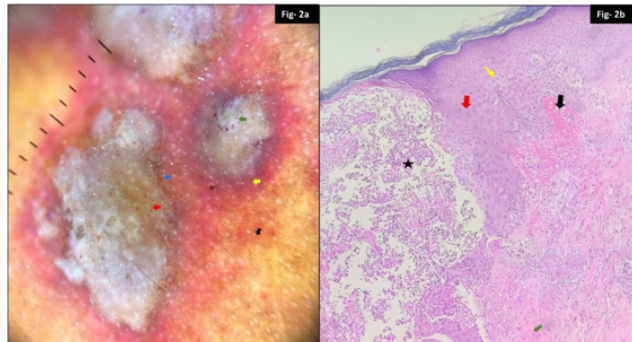

Figure 2: a: Dermoscopy showed white globules (green arrow), brown globules (black arrow), reddish-brown areas (yellow arrow), red dots (blue arrow) and yellow globules (red arrow); b: Histopathological examination revealed acantholytic epidermis with subcorneal blistering (black star), hypergranulosis (red arrow), spongiosis (yellow arrow), and neutrophilic exocytosis. The dermo-epidermal junction shows small foci of hemorrhage (black arrow). Dermis shows perivascular and peri adnexal mixed inflammatory infiltrate (green arrow).

3. Discussion

El Darouti and El Ela first published the definition of necrotizing acral erythema (NAE) in 1996, which is accepted as the diagnosis marker of hepatitis C

infection.² There is no preference for either gender and age of onset range from 35 to 55 years.³ Although the pathophysiology is not clear, hypoalbuminemia, hyperammonaemia, hyperglucagonemia, liver dysfunction and low zinc levels are thought to be responsible in this condition. Necrosis and loss of epidermal proteins result from hyperammonaemia. Prostaglandin production increases with hypoalbuminemia which may contribute to the inflammatory response in NAE.⁴ Since albumin is the protein that carries zinc, low albumin will reduce zinc. The degree of liver damage and skin severity are directly related to hepatitis C infection. Hepatitis C genotype and viral load are also important in the pathogenesis of NAE.^{5,6} NAE lesions are usually located on the dorsum of the feet and toes; However, the disease can affect the Achilles tendon, legs and knees joint and malleolus with itching, pain, burning sensation and dysesthesia. Dermoscopic findings of NAE often include white and yellow globules as well as scattered red macules at the lesion site. The scales are white with brown spots often appearing around them.⁷ The histopathological signs of NAE are acanthosis, epidermal spongiosis, and perivascular dermatitis in the acute stage. Therefore, in addition to the clinical lesions found in our case, dermoscopy and histopathological examination are additionally useful in the diagnosis of NAE. Differential diagnoses include psoriasis, pellagra, eczema, enteropathic acrodermatitis, and necrotizing erythema migrans.⁸ Despite a persistent high viral load, treatment with ribavirin and interferon alpha has demonstrated efficacy in improving the condition in patients with hepatitis C infection. The positive clinical outcome, even without zinc deficiency, is associated with zinc's ability to modulate the immune system, combat viruses, reduce inflammation, and act as an antioxidant. Administering oral zinc at a dosage of 220mg twice daily for a duration of up to 8 weeks has proven highly effective in eliminating the lesions.⁹ Additional therapeutic alternatives comprise systemic, intralesional, and topical corticosteroids, topical tacrolimus, and phototherapy.

4. Conclusion

Necrotizing acral erythema presents as a distinct condition characterized by specific clinical and histopathological features. It is consistently linked to hepatitis C infection and hepatic dysfunction. Oral zinc therapy, combined with antiviral treatment for hepatitis C, serves as the main approach for management. We highlight this case to raise awareness, as there's a risk of overlooking this condition, especially in areas where hepatitis C prevalence is low.

5. Source of Funding

None.

6. Conflict of Interest

None.

References


1. Raphael BA, Dorey-Stein ZL, Lott J, Amorosa V, Re V, Kovarik C, et al. Low prevalence of necrolytic acral erythema in patients with chronic hepatitis C virus infection. *J Am Acad Dermatol*. 2012;67(5):962–8.
2. Khader A, Sreekanth S, Manakkattu SP, John N. Necrolytic acral erythema as a manifestation of Crohn's disease and celiac disease - A report of two cases. *J Skin Sex Transm Dis*. 2020;2(2):130–3.
3. Das A, Kumar P, Gharami RC. Necrolytic acral erythema in the absence of hepatitis C virus infection. *Indian J Dermatol*. 2016;61(1):96–9.
4. Nofal AA, Nofal E, Attwa E, El-Assar O, Assaf M. Necrolytic acral erythema: A variant of necrolytic migratory erythema or a distinct entity. *Int J Dermatol*. 2005;44(11):916–21.
5. El-Darouti MA, Mashaly HM, El-Nabarawy E, Eissa AM, Abdel-Halim MRE, Fawzi MMT, et al. Leukocytoclastic vasculitis and necrolytic acral erythema in patients with hepatitis C infection: Do viral load and viral genotype play a role. *J Am Acad Dermatol*. 2010;63(2):259–65.
6. Fielder LM, Harvey VM, Kishor SI. Necrolytic acral erythema: case report and review of the literature. *Cutis*. 2008;81(4):356–60.
7. Ankad BS, Beergouder SL. Dermoscopy of inflammatory conditions: The journey so far. *EMJ Dermatol*. 2017;5(1):98–105.
8. Abdallah MA, Ghozzi MY, Monib HA, Hafez AM, Hiatt KM, Smoller BR, et al. Necrolytic acral erythema: a cutaneous sign of hepatitis C virus infection. *J Am Acad Dermatol*. 2005;53(2):247–51.
9. Inamadar AC, Shivanna R, Ankad BS. Necrolytic Acral Erythema: Current Insights. *Clin Cosmet Investig Dermatol*. 2020;13:275–81.

Author biography

Niraj Dhinoja, Senior Resident

Devna Pillai, 3rd Year Resident

Kishan Jadav, 2nd Year Resident

Rita Vora, Professor and Head  <https://orcid.org/0000-0002-3476-2463>

Cite this article: Dhinoja N, Pillai D, Jadav K, Vora R. Acute necrotizing acral erythema associated with hepatitis C: Histopathological dermoscopic correlation. *IP Indian J Clin Exp Dermatol* 2024;10(3):360–362.