



Case Report

Nevus lipomatosus cutaneous superficialis presenting as papilloma: A case report

Shreya Mehdiratta¹, Shagufta Tahir Mufti^{2,*}, Salim Tahir³, M.M.A. Faridi⁴

¹Dept. of Pathology, Era's Lucknow Medical College, Lucknow, Uttar Pradesh, India

²Dept. of Pathology, Career Institute of Medical Sciences and Hospital, Ghaila, Lucknow, Uttar Pradesh, India

³Dept. of General Surgery, Era's Lucknow Medical College, Lucknow, Uttar Pradesh, India

⁴Dept. of Pediatrics, Era's Lucknow Medical College, Lucknow, Uttar Pradesh, India



ARTICLE INFO

Article history:

Received 02-10-2021

Accepted 29-11-2021

Available online 11-12-2021

Keywords:

; Nevus

Lipomatosus

Groin

Hamartomatous

ABSTRACT

Nevus Lipomatosus Cutaneous Superficialis (NLCS) is an uncommon hamartomatous lesion of the skin. NLCS is classified into two clinical forms classic and solitary. Some authors consider this lesion as a type of connective tissue nevus. We report a rare case of solitary NLCS in a 69 year old male with a long history of pedunculated swelling in the right gluteal cleft with review of literature. On gross appearance the lesion was a grey brown, exophytic, cerebriform, smooth skin covered soft tissue mass measuring 4.5 cms in the largest dimension with a broad peduncle attached. On histopathological examination the lesion showed superficial and deep dermal infiltration of the adipose tissue with distortion of the dermal collagen.

This is an Open Access (OA) journal, and articles are distributed under the terms of the [Creative Commons Attribution-NonCommercial-ShareAlike 4.0 License](https://creativecommons.org/licenses/by-nc-sa/4.0/), which allows others to remix, tweak, and build upon the work non-commercially, as long as appropriate credit is given and the new creations are licensed under the identical terms.

For reprints contact: reprint@ipinnovative.com

1. Introduction

Nevus Lipomatosus Cutaneous Superficialis (NLCS) is an uncommon hamartomatous lesion of the skin also classified as non melanocytic skin tumor with lipomatous differentiation. NLCS is classified into two clinical forms; classic and solitary and the age of presentation depends on the form. Solitary form is more common than the classical type. In the classic form the age of presentation ranges from birth until the first three decades of life and is therefore referred to as the congenital form.¹ It is also called NLCS of Hoffmann and Zurhelle. Lesions are usually multiple showing a zonal pattern. In the solitary form age ranges from the third decade to the sixth decade of life and shows a wider body surface distribution. There is no reported gender, racial or familial predilection. Since mesenchymal dermal components other than fat cells, such as collagen bundles, elastic fibres, fibroblasts, nerve fibres and blood vessels are

altered in NLCS, some authors consider this lesion as a type of connective tissue nevus.

2. Case Report

A 69 year old male presented with a long history of pedunculated swelling in the right gluteal cleft to the surgical OPD at Era's Lucknow Medical College and Hospital, Lucknow, India. The swelling was slow growing and gradual in onset, painless and not associated with inflammation or any discomfort. Physical examination revealed single soft, well-defined, skin-coloured, cerebriform pedunculated mass measuring 4.5x3.5x2 cms. There were no associated café-au-lait macules or hypertrichosis in the area. Palpation of the lesion did not provoke any symptoms, and the rest of the physical examination result was unremarkable. The lesion clinically masqueraded as a gluteal papilloma. The lesion was completely excised and submitted for histopathological examination. On gross appearance the lesion was a grey

* Corresponding author.

E-mail address: shagufta.mufti@gmail.com (S. T. Mufti).

white to grey brown, exophytic, cerebriform, smooth, skin covered soft tissue mass with attached resection stump, altogether measuring 3.5x3x2 cm (Figure 1). Cut surface revealed yellowish white and soft to firm areas. Serial sections were submitted. The histopathological examination revealed skin and subcutaneous tissue. The epidermis showed hyperkeratosis and was thrown into pseudopapillary folds showing areas of atrophy and pseudoepitheliomatous hyperplasia with horn cyst formation. Mild superficial chronic perivascular infiltrate was present. Superficial and deep dermis showed lobules of mature adipocytes in between disorganized collagen bundles. The fat occupied 50-70% of the dermis (Figure 2). Few thick walled dilated congested blood vessels were seen. There was no evidence of encapsulation or connection with the subcutaneous fat on multiple sections examined. The adnexal structures were also reduced. In view of the gross and microscopic features, our case represents an example of very rare hamartomatous cutaneous skin lesion NLCS, composed of both ectodermal and mesodermal elements. There was no evidence of granuloma or malignancy. The clinical findings, along with the histologic features, indicated a diagnosis of NLCS.

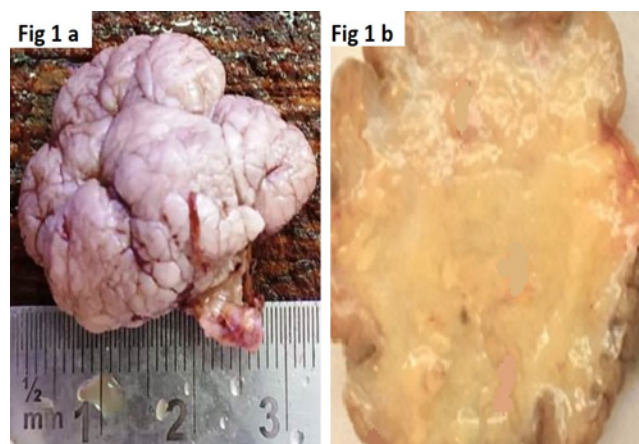

Fig. 1: **a:** External surface showing grey white to grey brown, exophytic, smooth, cerebriform skin covered soft tissue mass with attached resection stump; **b:** Cut surface showing yellowish white soft to firm areas.

3. Discussion

Nevus Lipomatosus Cutaneous Superficialis (NLCS), was first described by Hoffman and Zurhelle in 1921.² Subsequently few more cases have been reported thereafter.³⁻⁶ A case similar to ours was reported by Namazi MR.⁷ To the best of knowledge our case is among the rare ones reported to literature from India.

Lesions are asymptomatic in both forms, as observed in our patient. Various overlying skin changes have been reported, including ulceration, particularly after trauma or

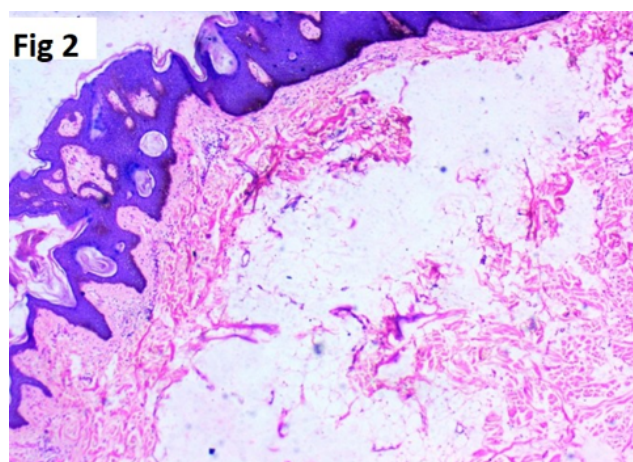

Fig. 2: 40X Haematoxylin and Eosin stained section showing hyperkeratosis, epidermal pseudopapillary folds, atrophy and pseudoepitheliomatous hyperplasia, superficial and deep dermal infiltration of adipose tissue in between disrupted collagen.

ischemia.⁸

NLCS may be associated with café-au-lait macules, comedo like alterations,⁴ hypertrichosis,⁹ folliculosebaceous component,¹⁰ or trichofolliculoma.¹¹ It may even mimic an acrochordon,¹² or be associated with massive lipoma and diffuse lipomatosis.¹³ Giant NLCS have also been reported by few authors.¹⁴

Most common sites for classic form of NLCS include gluteal cleft, pelvic girdle, lumbar area, buttocks and upper thigh and rarely the scalp, face, nose, neck, shoulder, thorax, genitalia and abdomen. Solitary forms show wide range of distribution with cases reported most frequently in gluteal cleft and on other locations such as scalp, eyelid, forehead, ear, neck, axilla, trunk, clitoris, thigh, knee, calf and soles.³⁻⁶ In solitary forms, a possibility of shape change from hemispherical to pedunculated is reported.^{5,6}

On histopathological examination NLCS reveals proliferation of mature adipocytes in the dermis with aggregates around blood vessels or eccrine glands. The epidermis may exhibit acanthosis, basket weave hyperkeratosis and increased basal pigmentation. Histopathologically, both forms are similar. There is no sexual predilection or familial predisposition.³⁻⁷

Nomura et al,¹ reported MRI findings in a one year old child as both T1- and T2-weighted imaging. T1-weighted imaging depicted a large high signal intensity subcutaneous mass on the patient's right shoulder, and the signal exhibited homogenous reduction on the fat-suppressed image. On the T2-weighted image, the mass exhibited fine mesh-like low signal intensity areas. The thickened skin exhibited strong contrast and contained some well-circumscribed ovoid areas which exhibited high signal intensity on T2-weighted images and were not enhanced. Kawaguchi et al,¹⁵ also reported similar CT and MRI findings in a series of 11

patients of NLSC.

There are various theories of etiopathogenesis. Degenerative changes in the dermal collagen fibres and elastic tissues may lead to deposition of the ectopic adipocytes. Focal heterotopic development of the adipose tissue may be another reason. There may be development of the ectopic adipocytes from the pre adipose tissues derived from the dermal perivascular mesenchymal tissues. The theories for predilection of pelvic girdle region include persistent pressure in the pelvic girdle area during intra uterine life or thickness of the fat pad in the pelvic girdle and predisposing to fat cell disorders. A consistent genetic anomaly has not been defined in these lesions, although there is one report of nevus lipomatosus exhibiting a 2p24 deletion.¹⁶ Literature search did not reveal recurrence of the lesion at the same site or at any other location.

An important differential diagnosis that is clinically similar to NLCS is smooth muscle hamartoma, which shares similar presentation. However, histologic examination was sufficient to differentiate between these two conditions and confirm the diagnosis of NLCS in our case.

4. Conflicts of Interest

The authors declare that there are no conflicts of interest regarding the publication of this paper.

5. Source of Funding

None..

References

- Nomura S, Rikimaru H, Kitami M, Ushio S, Sakurada J. Nevus lipomatosus cutaneous superficialis on the shoulder: A case report with MRI findings. *Radiol Case Rep*. 2019;13(10):1259–63.
- Hoffmann E, Zurhelle E. Ubreinen nevus lipomatodes cutaneous superficialis der linkenglutaalgegend. *Arch Dermatol Syph*. 1921;130:327–33.
- Carvalho GS, Cavalcanti SM, Herênio AS, Teixeira MA, Alencar ER, Gonçalves SP, et al. Nevus lipomatosus cutaneous superficialis. *An Bras Dermatol*. 2016;91(5):114–5.
- Ghosh SK, Bandyopadhyay D, Jamadar NS. Nevus lipomatosus cutaneous superficialis: An unusual presentation. *Dermatol Online J*. 2010;15(7):12.
- Jain A, Sharma A, Sharda R, Aggarwal C. Nevus Lipomatosus Cutaneous Superficialis: a Rare Hamartoma. *Indian J Surg Oncol*. 2020;11(1):147–9.
- Krich S, Meziane M, Bouzidi H, Bouyahyaoui Y, Gallouj S, Bennani A, et al. Hamartome lipomateux superficiel de Hoffmann-Zurhelle. *Pan Afr Med J*. 2015;21:31. doi:10.11604/pamj.2015.21.31.4773.
- Namazi MR. Nevus lipomatosus cutaneous superficialis of the groin arising in the fifth decade of life. *J Drugs Dermatol*. 2008;7(8):787–8.
- Yap FB. Nevus lipomatosus superficialis. *Singapore Med J*. 2009;50(5):161–2.
- Alsalmán HH, Alhallaf RA, Alhuzaimi A, Alhumidi AA, Alakeel A, Alsaif FM, et al. Hairy nevus lipomatosus cutaneous superficialis: A rare presentation. *JAAD Case Rep*. 2020;6(10):1116–8.
- Bancalari E, Martínez-Sánchez D, Tardío JC. Nevus lipomatosus superficialis with a folliculosebaceous component: report of 2 cases. *Pathol Res Int*. 2011;p. 105973. doi:10.4061/2011/105973.
- Agarwal A, Gulati HK, Das JK. Nevus Lipomatosus Cutaneous Superficialis Associated with Trichofolliculoma: An Uncommon Duet of Rare Pathologies. *Int J Trichology*. 2020;12(3):132–4.
- To L, Vazquez T, Izhakoff N, Zaiac M. Nevus Lipomatosus Cutaneous Superficialis Mimicking an Acrochordon. *Cureus*. 2021;13(2):13554. doi:10.7759/cureus.13554.
- Medell-Gago M, Guerra-Guerra T, González-Pérez O, Concepción-Quiñones L. Report of four cases including an unusual presentation associated with massive lipomas and diffuse lipomatosis. *Rev Esp Patol*. 2018;51(1):37–43.
- Das D, Das A, Bandyopadhyay D, Kumar D. Huge Nevus Lipomatosus Cutaneous Superficialis on Back: An Unusual Presentation. *Indian J Dermatol*. 2015;60(3):296–7.
- Kawaguchi M, Kato H, Tomita H, Hara A, Matsuo M. CT and MR imaging findings of solitary nevus lipomatosus cutaneous superficialis: radiological-pathological correlation. *Skeletal Radiol*. 2020;49(1):129–35.
- Cardot-Leccia N, Italiano A, Monteil MC, Basc E, Perrin C, Pedetour F, et al. Naevus lipomatosus superficialis: a case report with a 2p24 deletion. *Br J Dermatol*. 2007;156(2):380–1.

Author biography

Shreya Mehdiratta, 3rd Year Resident

Shagufta Tahir Mufti, Assistant Professor

Salim Tahir, Professor

M.M.A. Faridi, Professor and Dean

Cite this article: Mehdiratta S, Mufti ST, Tahir S, Faridi MMA. Nevus lipomatosus cutaneous superficialis presenting as papilloma: A case report. *IP Indian J Clin Exp Dermatol* 2021;7(4):367-369.